

The patients thank you for your generous donations towards their important imaging scans through the Tidwell Fund for Guatemala!



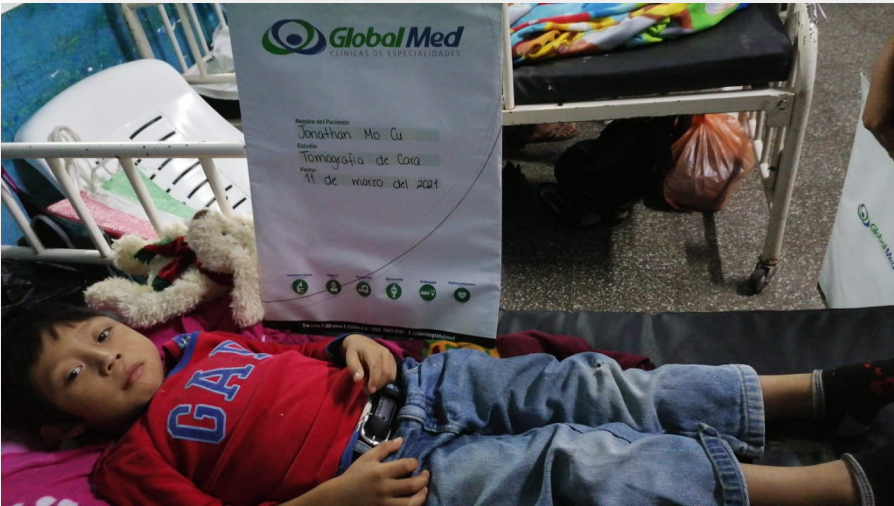

6-year-old boy with his CT scan result, who fell 9 feet and needed a head scan. Son of a 20-year-old widow.



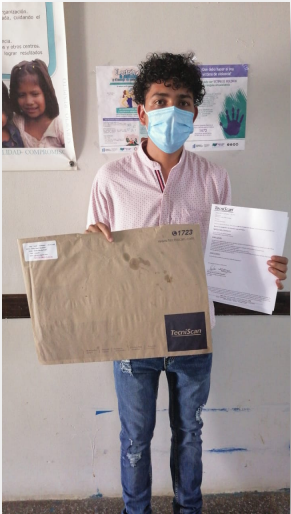

17-year-old patient with uncontrolled high blood pressure who got a scan of his adrenal glands to identify the cause of his high blood pressure.



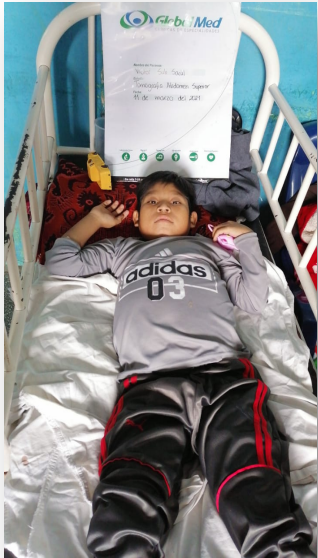

12-year-old patient for whom a CT scan was ordered due to a very large liver and abnormal laboratories.

